

## ENDOSCOPIC EXAMINATION REPORT: LOWER GI ENDOSCOPY

Date of procedure: .....

Case Number: .....

**Patient and client information:**

(card or stamp)

**PROCEDURE(S):** \_\_\_\_\_

Indication(s) for procedure: \_\_\_\_\_

Endoscope(s) used: \_\_\_\_\_

Forceps used: \_\_\_\_\_

Method of preparing colon: \_\_\_\_\_

**PROBLEMS/COMPLICATIONS:** None  Colonic preparation inadequate

Perforation  Excessive bleeding  Anesthetic complications  Excessive time  Other

Comments: \_\_\_\_\_

Unable to complete full examination: why? \_\_\_\_\_

Unable to obtain adequate biopsies: why? \_\_\_\_\_

Visualization obscured why? \_\_\_\_\_

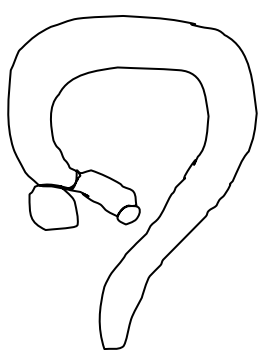
**SAMPLING:** Biopsy  Brush cytology  Washing  Aspiration

**DOCUMENTATION:** Video  Photographs

**COLON** Normal  Foreign body  Parasite(s)  Mass  Polyp

Visualized: ileo-colic valve  ceco-colic valve (dog)  cecum (cat)

If did not see ileo-colic valve area, how far was the scope advanced? \_\_\_\_\_

Lesion	Code	Comments (include location)
Hyperemia/vascularity		
Discoloration		
Friability /Hemorrhage		
Erosion/ulcer		
Intussusception		
Stricture		
Artifact		
Other		

Code: Normal = 0 Mild = 1 Moderate = 2 Severe = 3

**ILEUM NOT EXAMINED**

- Tried to pass scope through ileocolic valve: Successful  Unsuccessful
- Tried to biopsy the ileum: Successful  Unsuccessful
- Biopsies taken by: Direct visualization  Blindly passing forceps through ileocolic valve

Normal  Foreign body  Parasite(s)  Mass

Lesion	Code	Comments (include location)
Can't inflate lumen		
Hyperemia/vascularity		
Edema		
Discoloration		
Friability/Hemorrhage		
Erosion/ulcer		
Lacteal dilatation		
Texture of mucosa		
Mass		
Other		

**CECUM NOT EXAMINED**

- Tried to intubate the cecum (dogs): Successful  Unsuccessful

Normal  Foreign body  Parasite(s)  Mass

Lesion	Code	Comments (include location)
Can't inflate lumen		
Hyperemia/vascularity		
Edema		
Discoloration		
Friability/Hemorrhage		
Texture		
Erosion/ulcer		
Other		

Code: Normal = 0 Mild = 1 Moderate = 2 Severe = 3

Comments and Recommendations: \_\_\_\_\_  
 \_\_\_\_\_  
 \_\_\_\_\_  
 \_\_\_\_\_  
 \_\_\_\_\_

Endoscopist signature \_\_\_\_\_



This standard form was developed by the WSAVA Gastrointestinal Standardization Group (Drs Washabau, Willard, Hall, Jergens, Day, Mansell, Wilcox, Minami, Guilford, and Biltzer) with sponsorship from Hill's Pet Nutrition